CASE REPORT

FECALITH IN THE ILEUM CAUSING OF INTESTINAL OBSTRUCTION

Qurrat-ul-Ain, Syeda Anam Azhar, Sumera Baloch, Sohaib Ahmed Khan*, Areeba Salim Department of Surgery, Civil Hospital, Karachi, *Dow University of Health Sciences, Karachi-Pakistan

Small bowel obstruction is one of the common conditions presenting in surgical wards, however fecalith is one of the rare causes of bowel obstruction. We present here a case of 65 years old lady, who presented with sub-acute intestinal obstruction. In spite of the initial diagnosis being sigmoid volvulus, exploratory laparotomy revealed a focolith in ileum which was retrieved through an enterotomy and primary closure was done. The patient recovered uneventfully. Thus emphasizing the need of through history and workup which steer us to the correct diagnosis.

Keywords: Fecalith, intestinal obstruction, enterotomy, ileum, small gut obstruction

J Ayub Med Coll Abbottabad 2015;28(1):189-90

INTRODUCTION

One of the less common causes of small bowel obstruction is a fecalith, usually involving the descending colon or rectum. A fecalith can also be found in the caecum or other parts of the colon¹ and the main causes are congenital deformity of body² or gut and diverticular disease^{3–6}. Although a fecalith causing intestinal obstruction in the ileum is rare⁷, we are reporting a case of small bowel obstruction secondary to fecalith impaction in the terminal ileum initially suspected to be a sigmoid volvulus.

CASE REPORT

A 65 years old female presented through the Emergency Department with the presenting complains of constipation for 10 days and abdominal pain and distension for 7 days. Initially the patient was unable to pass stools only but after 3 days she was neither able to pass faeces nor flatus. Abdominal pain and distension followed which was a gradual in onset, progressive, dull ache, initially more in the lower abdomen but it then involved the whole abdomen. This was associated with projectile, watery, yellow coloured vomitus. There is no history of fever, jaundice etc. She was a known case of diabetes and hypertension since 10 years, taking oral medications. On examination she had a pulse of 98 beats/min, BP of 130/70 mmHg and was afebrile. Abdomen was distended, firm, and mildly tender all over. Gut sounds were sluggish. DRE revealed an empty rectum. Baseline labs were within normal limits. Erect CXR and supine abdominal X-ray were ordered and showed dilated bowel loops with twisting of the sigmoid. A working diagnosis of sigmoid volvulus was made. Keeping in view the co morbidities and the age of the patient, endoscopic decompression was attempted and a rectal tube was placed. The patient was asymptomatic for 2 days but after removal of rectal tube she again developed progressive abdominal distension and so an exploratory laparotomy was done on the 5th day of admission. A massively dilated gut from stomach to ileum was found and a stone was palpable 3 feet proximal to iliocolic junction. An incision was given over it by means of diathermy (Figure-1) and a stone of 2.5×2×2 cm was retrieved (Figure-2). Milking of the gut was done and around 2600 ml of feculent materialwas aspirated. The ileum was closed in two layers, the cavity was washed and a drain was placed. A biopsy of the stone showed acellular material only. The drain was removed on the 2nd post-operative day. Return of bowel functions was observed on the same day.

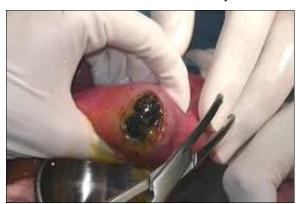

Figure-1: Enterotomy done, stone and feculent material retrieved



Figure-2: Fecalith of 2.5×2×2 cm

DISCUSSION

Mechanical or functional obstruction of the small bowel eventually results in a condition called small bowel obstruction (SBO). This is a common clinical condition and 20% of admissions for acute abdominal pain are due to this condition. Sep. Small bowel obstruction due to post-operative bands and adhesions is not uncommon. Hernias, bands, congenital or acquired, tuberculosis, lymphomas and inflammatory bowel disease are other common causes of small bowel obstruction Furthermore, gallstone, worm bolus, bezoars are intraluminal causes of intestinal obstruction. A fecalith or enterolith, however, is a very uncommon cause of small bowel obstruction in an apparently normal gut with mild adhesions. 10

Fecalith is defined as a concretion of dry compact faeces formed in the intestine or vermiform appendix. Typically, the presenting complains of faecal impaction are very similar to that of intestinal obstruction. These include but are not limited to constipation, abdominal pain and distension, nausea, vomiting, and anorexia. After compiling a detailed history and conducting a thorough physical examination, plain abdominal films are indicated to investigate anyintraluminal faeces or signs of obstruction. 11,12 USG and CT scans are useful in the diagnoses of jejunalenteroliths^{6,9,10} and may prove of some help in ileal stones. Treatment for ileal decompression should ideally be personalized in the setting of faecal impaction depending on the cause and patient factors^{13,14} such as in our case where initially non-surgical intervention was planned. Surgical treatment of fecalith should be planned if conservative treatment¹³ with gastrointestinal decompression, rehydration and correction of electrolytes imbalances fails. Laparotomy and milking of enteroliths distally into the colon, crushing or enterotomy are adequate in most cases 10 as it proved to be the main course of treatment in our case as well. Seriously ill patients benefit from resection of the diseased bowel with primary anastomosis and colon resection should be considered in recurrent cases associated with megacolon. 10,12 In conclusion,

proper initial diagnosis and management of the condition can prevent much unnecessary suffering, many laparotomies, and even colostomies.¹⁵

Conflict of interests: The authors declare that there is no conflict of interests regarding the publication of this paper.

REFERENCES

- Memarsadeghi M. Pokieser P, Bischof G, Rödler S, Stacher G. Gross segmental dilatation of sigmoid colon containing coprolith. Emerg Radiol 2000;7(2):108–10.
- Colapinto MN, Vowinckel EA, Colapinto ND. Complete Currarino syndrome in an adult, presenting as a fecalith obstruction: report of a case. Can J Surg 2003;46(4):303–6.
- Webster PJ, Hyland A, Bilkhu A, Hanavadi S, Sharma N. Perforated Jejunal Diverticula Secondary to a Large Faecolith: A Rare Cause of the Acute Abdomen. Case Rep Surg 2014;103943.
- Wong CK, Noblett HR, Aslam A. Coecal fecolith, an unusual presentation of cecal septum. J Pediatr Surg 1996;31(10):1433–4.
- Rajput MJ, Memon AS, Rani S. Diverticulosis of the jejunum as a cause of intestinal obstruction. JLUMHS 2007;6(3):130–1.
- Kumar BR, SandoNS. Jejunal diverticulosis with enterolith presenting as acute intestinal obstruction. Indian J Surg 2005;67(4):219–21.
- Nyberg SL, Sutherland DE. Fecalith Impaction of the Terminal Ileum in a Diabetic transplant recipient. Am J Gastroenterol 2000;95(11):3286-7.
- 8. Foster NM, McGory ML, Zingmond DS, Ko CY. Small bowel obstruction: a population-based appraisal. J Am Coll Surg 2006;203(2):170–6.
- Klaus Bielefeldt, Anthony J. Bauer. Approach to the patient with ileus and obstruction. In: Tadataka Yamada (eds.) Principles of Clinical Gastroenterology. (Kindle Edition): John Wiley & Sons; 2011
- 10. Chowdhury G, Kumar A, Rahman A, Das B. Uncommon cause (fecolith or enterolith) of small intestinal obstruction in the adult. Pulse 2009;3(1):35–7.
- Araghizadeh F. Fecal impaction. Clin Colon Rectal Surg 2005;18(2):116–9.
- 12. Hussain ZH, Whitehead DA, Lacy BE. Fecal Impaction. Curr Gastroenterol Rep 2014;16(9):404.
- 13. Springer JE, Bailey JG, Davis PJ, Johnson PM. Management and outcomes of small bowel obstruction in older adult patients: a prospective cohort study. Can J Surg 2014;57(6):379–84.
- Zhao W, Ke M. Report of an Unusual Case with Severe Fecal Impaction Responding to Medication Therapy. J Neurogastroenterol Motil 2010;16(2):199–202.
- Sarsu SB, Belen B, Karakus SC, Koku N. Fecalith Causing Intestinal Obstruction in a Patient with Seckel Syndrome. APSP J Case Rep 2014;5(2):22.

Address for Correspondence:

Qurrat-ul-Ain, Department of Surgery, Unit 4, Civil Hospital, Karachi-Pakistan

Email: qurrat.dumhs@gmail.com