ORIGINAL ARTICLE PROTECTIVE ROLE OF GINSENG AGAINST GENTAMICIN INDUCED CHANGES IN KIDNEY OF ALBINO MICE

Muhammad Irfan Qadir, Mohammad Tahir*, Khalid P Lone, Bushra Munir, Waqas Sami Department of Anatomy, Amna Inayat Medical College, Sheikhupura, *University of Health Sciences Lahore, Pakistan

Background: Use of gentamicin is now limited due to its toxic effects, mainly on kidney and vestibular system. Herbal products including ginseng has been reported to possess protective effects against drugs induced nephrotoxicity in experimental animals. The current investigation was designed to evaluate the effects of ginseng on gentamicin induced nephrotoxicity. Methods: Eighteen male albino mice of 6–8 weeks age, were divided into 3 groups. Group-A served as control and was given normal mouse diet; Group-B was given 80 mg/Kg/day of gentamicin intraperitoneally dissolved in 1 ml of distilled water for fifteen days. Group-C was given 80 mg/Kg/day of gentamicin intraperitoneally dissolved in 1 ml of distilled water along with 100 mg/Kg/day of ginseng orally dissolved in 1 ml of distilled water, also for fifteen days. At the end of the experiment, blood was drawn from each animal by cardiac puncture for renal function tests. Each animal was then sacrificed and kidneys removed for routine histological studies. Results: In group B, weight of the animals and kidneys decreased and there was significant increase in mean serum urea, creatinine and intraluminal diameter (p < 0.001) of proximal convoluted tubules as compared to the controls (group-A). Moderate to severe necrotic and degenerative changes in proximal convoluted tubules were seen in this group. When the Ginseng and gentamicin were given together (group-C), a statistically significant improvement in the mean body and kidney weight along with improvement in renal function tests and tubular diameter were seen ($p \le 0.001$). Conclusion: It appears that Ginseng has some protective role against gentamicin induced nephrotoxicity.

Keywords: Gentamicin, ginseng, nephroprotective role, nephrotoxicity, serum urea, serum creatinine

INTRODUCTION

Gentamicin is one of the common amino glycosides that have been used for the treatment of various bacterial infections. After oral administration, gentamicin is not very effective because it is not absorbed to an appreciable extent from the intestinal tract. The recommended routes of administration of gentamicin are intravenous, intramuscular, intraperitoneal or topical.¹ Its use is now limited due to its toxic effects, mainly on kidney and vestibular system.² Nephrotoxic effects of gentamicin treatment are due to its accumulation in renal cortical tubular epithelial cells.³ Membranous structures that can be damaged by gentamicin include lysosomes. mitochondria. microsomes. Lysis of lysosomes containing gentamicin may release acid hydrolases which causes disruption of critical intracellular processes including mitochondrial respiration, electron transport chain, and microsomal protein synthesis.⁴ It has been reported to stimulate the generation of reactive oxygen species⁵, form iron drug complex⁶ that leads to renal damage.

Herbal products including ginseng has been reported to possess protective effects against drugs induced nephrotoxicity in experimental animals.⁷ The mechanism by which ginseng exerts its activity is presumably through hypothalamus-pituitary-adrenal axis.⁸ Tran *et al.* (2002) conducted an experimental study on guinea pigs and stated that ginseng may reduce cell damage induced by toxic substances, act to stabilize cell membranes⁹ and protect tissues from damage by inhibiting lipid peroxidation¹⁰. These effects may be due to the antioxidant nature of ginseng.¹¹ Blood urea and creatinine are raised significantly in gentamicin induced nephrotoxicity.¹² Treatment with ginseng had been reported to normalize values of raised blood urea and creatinine.¹³ However, role of ginseng on nephrotoxic effects of gentamicin have not received proper attention. The current investigation was, therefore, designed to evaluate the effects of ginseng on gentamicin induced nephrotoxicity.

MATERIAL AND METHODS

This study was an experimental Randomized Control Trial (RCT) conducted at the Experimental Research Laboratory of University of Health Sciences Lahore. Eighteen male albino mice 6–8 week old, weighing 20–25 gm each were procured from National Institute of Health, Islamabad. They were kept under controlled temperature (23–25 °C), humidity (60%), light and dark cycles of 12 hours each and allowed to acclimatize for one week. The animals were fed on standard mice diet and water *ad libitum* and were weighed at the start of experiment. The animals were then randomly divided into three groups, having six mice each. Group A served as control and were given 1 ml distilled water per day by mouth, in addition to water *ad libitum*. Group B

was given 80 mg/Kg/day of gentamicin intraperitoneally dissolved in 1 ml of distilled water for fifteen days. Group C was given 80 mg/Kg/day of gentamicin intraperitoneally dissolved in 1 ml of distilled water along with ginseng orally at the dose of 100 mg/Kg/day dissolved in 1 ml of distilled water for fifteen days. The body weight of each animal was recorded twice weekly and also at the end of the experimental period when each animal was taken out of cage and euthanized under chloroform before 2 ml of blood was taken in 5 ml disposable syringe by cardiac puncture. Serum was separated and stored at -20 °C for measuring urea and creatinine. Both metabolites were measured by using commercially available kits of "Human Company". Each animal was then sacrificed, kidneys removed and examined for gross changes, 2 mm³ pieces were taken for routine histology and fixed in 10% formalin. Sections were cut at five micron on a motorized microtome and stained with H and E.

Intra-luminal diameter of proximal convoluted tubules was measured using ocular micrometer. The tubules from ten randomly selected fields in the cortex were assessed for tubular necrosis, cellular vacuolation, condition of their lumen and scored as:

- Normal (-)= No tubular necrosis
- Mild (+)= Less than quarter of the total number of proximal tubule (<25%)
- Moderate (++)= When there was involvement of less than half of the tubules (26–50%)
- Severe (+++)= When more than half of the proximal tubules showed necrosis (>50%)

Mean scores of histological changes were calculated and the frequency of histological changes in renal tubules was expressed in percentage.

The data was analysed using SPSS version 17. Mean±SE is given for quantitative variables. One way ANOVA was used to compare the groups and Tukey post hoc test was used for detail analysis. Fisher Exact Test was applied to observe association between qualitative variables. Differences between groups were considered to be statistically significant, if p<0.05.

RESULTS

All animals of groups A and C were healthy and active; however, the animals of group B showed irritating behaviour. The mean body weight of the animals at the start of experiment was 23.66 ± 0.33 , 24.33 ± 0.42 and 24.66 ± 0.42 gm for groups A, B and C respectively. ANOVA showed that there was no difference between groups weight. The body weights decreased significantly after treatment with gentamicin however, it improved when gentamicin and ginseng were given together (group C). The Similar changes were seen in the kidney weights. The difference in the

kidney weight between groups A and C and groups B and C was not significant. Serum urea and creatinine increased (p<0.001) after treatment with gentamicin while they came towards control groups in group C but were still different from group B. These data have been summarized in Table-1.

Examination of renal cortex from group A (Control) showed normal renal corpuscles. Glomerular capillaries were observed in all sectional profiles. The cortical tubules made the bulk of parenchyma and mainly consisted of proximal and distal convoluted tubules in addition to collecting tubules (CT). Proximal convoluted tubules (PCT) were lined by simple cuboidal epithelium, having prominent brush borders and acidophilic cytoplasm. Distal convoluted tubules (DCT) were identified on account of simple cuboidal epithelium, clearly defined and wider lumen, than those of the PCT, closely packed nuclei per section (Figure-1).

In group B, the proximal convoluted tubules in cortex were dilated and showed patchy necrosis, loss of brush border, presence of cellular debris and accumulation of inflammatory exudates within their lumen. The epithelial cells of proximal convoluted tubules showed hydropic changes with cytoplasmic vacuolations at some places. Some of the tubules exhibited desquamated epithelial cells in their lumina. The nuclei of these cells were swollen and karyolitic (Figure-2).

Kidneys from group C showed less nephrotoxic effects compared to those in group B. The difference was statistically significant when the effects as tubular necrosis, inflammatory cellular infiltration (Figure-3 and 4) of group C were compared with those in group B (p<0.05). However, in group C, there were areas of interstitial haemorrhage and vascular congestion as compared to those in groups A and B (Figure-3).

Tubular Necrosis: Significant association was observed between percentages of tubular necrosis and various groups (Fisher Exact test: p<0.001). In group B, proximal tubular necrosis was moderate (++) in 1 animal, severe (+++) in remaining 5 animals with the percentages of 16.66 and 83.33 % respectively. In group C, proximal tubular necrosis was mild (+) in 1 animal, moderate (++) in 4, severe (+++) in remaining 1 animal with the percentages of 16.66, 66.66, and 16.66 % respectively showing significant improvement in the condition of kidney parenchyma.

Luminal diameter of proximal convoluted tubules in group B was noticeably increased as compared to groups A and C. Significant difference (p<0.001) was observed in the tubular luminal diameter among all the groups (Table-1).

gentamicin (80 mg/Kg/day) intraperitoneally and ginseng (100 mg/Kg/day) orally for 15 days. (Mean±SE)				
Parameter	Group A	Group B	Group C	р
Body weight (g)	25.50±0.50	17.16±0.30	21.83±0.47	< 0.001
Kidneys weight (g)	0.39±0.001	0.37±0.005	0.38±0.004	< 0.001
Serum urea (mg/dl)	34.73±0.84	66.40±0.54	47.73±0.69	< 0.001
Serum creatinine (mg/dl)	0.53±0.04	1.41±0.08	0.68 ± 0.08	< 0.001
Mean Tubular Diameter (µm)	41.45±0.04	60.71±1.20	48.13±0.64	< 0.001

Table-1: Mean body and kidney weight, serum urea, creatinine and tubular diameter of animals treated with gentamicin (80 mg/Kg/day) intraperitoneally and ginseng (100 mg/Kg/day) orally for 15 days. (Mean±SE)

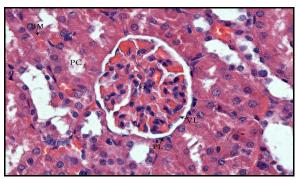

Figure-1: Section of kidney from group A, showing glomerulus (G), parietal layer (PL), and visceral layer (VL), proximal convoluted tubule (PC) lined with cuboidal epithelium and intact basement membrane (BM). ×400; H&E.

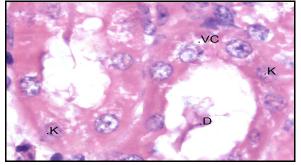

Figure-2: A section of kidney from group B, showing damaged and dilated tubule with desquamating epithelium having cytoplasmic vacuolations (VC), karyolitic nuclei (K) and intraluminal cellular debris (D). ×1000; H&E.

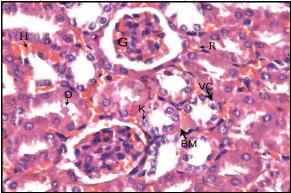

Figure-3: Photomicrograph of histological section of kidney from group C,

most tubules have smudged appearance, showing glomerulus (G), karyolitic nuclei (K) cytoplasmic vacuolations (VC) intact basement membrane (BM), intra luminal cellular debris (D), interstitial haemorrhage (H) and congested blood vessel containing red blood cells (R). Stain H&E ×400.

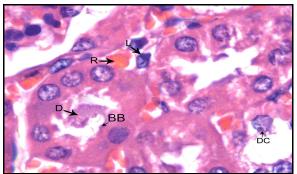

Figure-4: A section of kidney from group C, showing cortical tubules containing luminal cellular debris (D), their epithelial cells bear brush borders (BB), dropping out cell (DC), lymphocyte (L) and red blood cells (R) are also seen. ×1000; H&E.

DISCUSSION

Our findings show that in group B, gentamicin produced statistically significant loss of body and kidney weight when given alone. This decrease is probably due to the anorexia and partial renal failure leading to acidosis as reported earlier.^{14,15} However, when gentamicin was given concomitantly with the ginseng, there was an improvement both in the body and kidney weight in the group C animals. When the body and organ weights of group C were compared with those of groups A and B, the difference compared to group A was statistically insignificant (p>0.05); however, the difference was still significant (p < 0.05). These results show that although some amelioration in body and organ weights occurred after giving ginseng, complete reversal of the toxic effects of the gentamicin were not achieved. May be a higher dose or treatment for a longer time would have completely ameliorated the toxic effects of the gentamicin on kidney. Further, studies are suggested in this direction.

As reported in the results that gentamicin had increased the serum urea and creatinine when given alone. However, like body and organ weights, these parameters also showed improvement in group C animals. This improvement seem to presumably be due to the amelioration of gentamicin induced oxidative injury to the tubular system. Lipsky *et al*¹⁶ had earlier reported similar toxic effects of gentamicin¹⁶ and Yokozawa *et al*¹³ reported the improvement in these effects by ginseng treatment.

The fact that ginseng prevented toxic effects of gentamicin was observed in histological studies also.

Kacew, (1989) had earlier reported that gentamicin caused tubular necrosis and loss of brush borders.¹⁷ Our observations corroborate the findings and those of Morsy (2002) and Fatima (2003), who found that ginseng alleviated the deleterious effects of pesticides, ochratoxin and prophenophos on kidney tissue that had been grossly altered after treatment with these pesticide.^{18,19}

Kosek *et al*²⁰ reported that gentamicin accumulated in renal cortex due to its reabsorption in proximal convoluted tubules causing degeneration and necrosis of the epithelial cells of the tubules similar to those observed in the current investigation. However in group C, the luminal diameter of proximal convoluted tubules improved as compared to group B, and was comparable to those in group A. This finding is also in accord with those observed by Fatima¹⁹, who reported that treatment of rats with ginseng alleviated deleterious effects of (insecticide) on renal tubules.

The probable mechanism by which gentamicin causes tubular damage is reported to be lipid peroxidation and oxidative injury.²¹ Gentamicin enters proximal tubular cells, by interaction between cationic drug and anionic phospholipids of cell membrane as a first step, causing iron release from renal cortical mitochondria and forming iron drug complex, a potent catalyst of free radicals formation.²² Reactive oxygen species (ROS) attack DNA and cause renal damage by inducing mesengial cell contraction and altering the filtration surface area leading to decrease in glomerular filtration rate. Gentamicin treatment induced a strong accumulation of oxidants in the kidney and inhibited protein synthesis and DNA replication.⁴ Gentamicin is the treatment of choice for serious infections caused by Streptococcus pyogenes; since nephrotoxicity is its major side effect, therefore, an antidote which is cheap and effective shall provide impunity for its use in the cases where its use appear to be imperative.

The mechanisms involved in ginseng's protective effects are mainly its antioxidant, antiinflammatory and anti-proliferative properties.²³ Beneficial effects of ginseng are due to the presence of phenolic acids and flavonoids which are responsible for increase in renal blood flow²⁴ and elimination of free radicals, thus protecting from gentamicin induced oxidative injury. Ginseng protects cell organelles of rats from lipid peroxidation induced by various toxins²⁵ and cause increase in amount of ribosome in rough endoplasmic reticulum, reflecting its ability to synthesize protein²⁶. These findings may conduce improvements in renal function.

Several antioxidants that scavenge or interfere with production of reactive oxygen species (ROS) have been used successfully to ameliorate gentamicin nephropathy.²⁷ It is evident from our work that gentamicin caused tubular necrosis, increase in serum urea and creatinine. However these effects were mostly ameliorated in the animals simultaneous treated with ginseng indicating that considerable protection is afforded by ginseng however, detailed studies are needed to confirm and study the mechanism of action of ginseng in amelioration of nephropathy.

CONCLUSION

Ginseng has some protective role against gentamicin induced nephrotoxicity.

REFERENCES

- Ali MZ, Goetz MB. A meta-analysis of the relative efficacy and toxicity of single daily dosing versus multiple daily dosing of aminoglycosides. Clin Infect Dis 1997;24:796–809.
- Humes DH, Weinberg JM, Knauss TC. Clinical and pathophysiologic aspects of aminoglycoside nephrotoxicity. Am J Kidney Dis 1982;2(1):5–29.
- Just M, Erdmann G, Habermann E. The renal handling of polybasic drugs. Gentamicin and aprotinin in intact animals. Arch Pharmacol 1977;300(1):57–66.
- Sundin DP, Sandoval R, Molitoris BA. Gentamicin inhibits renal protein and phospholipid metabolism in rats: Implications involving intracellular trafficking. J Am Soc Nephrol 2001;12:114–23.
- 5. Shah SV, Walker PD. Reactive oxygen metabolites in toxic acute renal failure. Ren Fail 1992;14:363–70.
- Priuska EM, Schacht J. Formation of free radical by gentamicin and iron and evidence for an iron gentamicin complex. Biochem Pharmacol 1995;50:1749–52.
- Kang KS, Kim HY, Yamabe N, Nagai R, Yokozawa T. Protective effect of sun ginseng against diabetic renal damage. Biol Pharm Bull 2006;29:1678–84.
- Liu RJ, Wang S, Liu H, Yang L, Nan G. Stimulatory effect of saponin from Panax ginseng on immune function of lymphocytes in the elderly. Mech Ageing Dev 1995;83(1):43–53.
- Tran QL, Adnyana, IL, Tesuka Y, Saiki I, Kurashigo Y, Tran QK, *et al.* Hepatoprotective affect of ginsenoside R2 the major saponin from Vietnamese ginseng (Panax Vietnamenesis). Planta Med 2002;68:405–6.
- Lee HC, Hwang SG, Lee YG, Sohn HO, Lee DW, Hwang SY, *et al. In vivo* effects of panax ginseng extracts on the cytochrome P450 dependent monooxygenase system in the liver of 2,3,7,8 tetrachlorodibenzo-p-dioxin exposed guinea pig. Life Sci 2002;71:957–69.
- 11. Nishino H, Tokuda H, Ii T, Takemura M, Kuchide M, Kanazawa M, *et al.* Cancer chemoprevention by ginseng in mouse liver and other organ. J Korean Med Sci 2001;16:S66–9.
- 12. Cooper K, Bennett WM. Nephrotoxicity of common drugs used in clinical practice. Arch Intern Med 1987;147:1213–8.
- Yokozawa T, Zhou JJ, Hattori M, Inaba S, Okada T, Oura H. Effects of ginseng in nephrectomized rats. Biol Pharm Bull 1994;17:1485–9.
- 14. Chen X, Gillis CN, Moalli R. Vascular effects of ginsenosides in vitro. Br J Pharmacol 1984;82:485–91.
- Ali BH, Abdel Gayoum AA, Bashir AA. Gentamicin nephrotoxicity in rat: some biochemical correlates. Pharmacol Toxicol 1992;70:419–23.
- Lipsky JJ, Cheng L, Sacktor B, Leitman PS. Gentamicin uptake by renal brush border membrane vesicles. J Pharm Clin Ther 1980;215:390–3.
- Kacew S. Inability of nitrendipine to protect against gentamicin nephrotoxicity in rats. Biomed Environ Sci 1989;2(2):160-6.

- Morsy FA. Protective effect of ginseng against toxic effects of ochratoxin in kidney of male rats. Egypt Hosp Med 2002;7:151–67.
- Morsy FA. Protective effect of vitamin c and ginseng on experimental liver and kidney injuries induced by insecticide profenophos in male rats. Egypt J Hosp Med 2003;10:34–51.
- Kosek JC, Mazze, RI, Cousions MJ. Nephrotoxicity of gentamicin. J Lab Invest 1974;30(1):48–57.
- 21. Parlakpinar H, Koc M, Polat, Vardi N, Ozer M, Turkoz Y, *et al.* Protective effect of aminoguanidine against nephrotoxicity induced by amikacin in rats. Urol Res 2004;22:278–82.
- Baliga R, Ueda N, Walker PD, Shah SV. Oxidant mechanisms in toxic acute renal failure. Drug Metab Rev 1999;11:971–7.
- 23. Sung H, Kang SM, Lee MS, Kim TG, Cho YK. Korean red ginseng slows depletion of CD4 T cells in human

immunodeficiency virus type 1 infected patients. Clin Diag Lab Immunol 2005;22:497–501.

- 24. Hattori T, Ito M, Suzuki Y. Studies on antinephritic effects of plant components in rats and effect of ginsenosides on original type anti GBM nephritis in rats and its mechanisims. Folia Pharamacol 1991;97:127–34.
- Carabin IG, George A Burdock GA, Chris Chatzidakis C. Safety assessment of Panax ginseng. Int J Toxicol 2000;19:293–301.
- Zhang Y. [Protective effects of ginsenosides on warm ischemic damages of the rabbit kidney]. Zhonghua Yi Xue Za Zhi 1992;72(2):84–5, 127–8. [Article in Chinese]
- 27. Nakajima T, HIShida A, Kato A. Mechanisms for protective effects of free radical scavengers on gentamicin mediated nephrotoxicity in rats. Am J Physiol 1994;266(3 part 2):F425–31.

Address for Correspondence:

Professor. Mohammad Tahir, Chairman Department of Anatomy, University of Health Sciences Lahore, Pakistan **Tel:** +92-42-99231304–9/**ext**:339, **Cell:**+92-300-8505979

Email: babari1@gmail.com